

### **COVID 19-AN UPDATE ON ORAL CHANGES**

#### **ABSTRACT**

The Severe Acute Respiratory Syndrome (SARS) coronavirus-2 is a novel coronavirus belonging to the family Coronaviridae originating in Wuhan, China has created a impact across the globe. The disease has been declared a pandemic by the WHO on March 11, 2020. In this review, an update on virology, pathophysiology, clinical presentation with detailed update on oral manifestations

Key words: SARS COV2,COVID,ORAL, MANIFESTATIONS

#### **INTRODUCTION**

A series of acute atypical respiratory disease occurred in Wuhan, China in dec 2019 which rapidly spread from Wuhan to other areas. The pathogen responsible for such **disease** was found to be a novel coronavirus belonging to the family Coronaviridae. Hence the severe acute respiratory syndrome coronavirus-2 (SARS-CoV-2) was coined by WHO) due to its high similarity to SARS-CoV, which caused acute respiratory distress syndrome (ARDS) and high mortality during 2002–2003 [1].

World Health Organization (WHO) declared COVID 19 as a Pandemic on March 11, 2020 . The SARS-CoV-2, which started initially as severe pneumonia outbreak in China, has now

quickly spread all throughout the globally, COVID-19 has affected large number of people being reported in approximately 200 countries and territories [2,3]. As of Dec 7th, 2020, there have been 66,729,375 confirmed cases of COVID-19 with 1.5 million deaths(4).

### **VIRAL ENTRY AND INVASION INTO HOST CELL (PATHOPHYSIOLOGY)**

Coronaviruses are enveloped containing single-stranded RNA viruses of ~30 kb. a wide variety. They are largely divided into four genera;  $\alpha$ ,  $\beta$ ,  $\gamma$ , and  $\delta$  based on their genomic structure.  $\alpha$  and  $\beta$  coronaviruses infect only mammals [5]. Human coronaviruses such as 229E and NL63 are alpha coronavirus which are responsible for common cold . whereas SARSCoV, Middle East respiratory syndrome coronavirus (MERS-CoV) and SARS-CoV-2 belong to  $\beta$  coronaviruses.

The virus is transmitted via respiratory droplets and aerosols from person to person. Once inside the body, the virus binds to host receptors and enters host cells through endocytosis or membrane fusion [6]. The virus follows series of steps after gaining entry into the host cells: attachment, penetration, biosynthesis, maturation and release. After getting attached to the host receptors, penetration happens through endocytosis or membrane fusion into the host cell. Once viral contents are released inside the host cells, viral RNA enters the nucleus for replication. viral proteins (biosynthesis) are synthesized by viral MRNA Then, new viral particles are made (maturation) and released. Coronaviruses has four structural proteins; Spike (S) glycoprotein protruding from the viral surface, which determines the diversity of coronaviruses and host tropism. Spike comprises two functional subunits; S1 subunit is responsible for binding to the host cell receptor and S2 subunit is for the fusion of the viral and cellular membranes Membrane (M), envelop (E) and nucleocapsid (N) [7]. Angiotensin converting enzyme 2 (ACE2) was identified as a functional receptor for SARS-CoV [8]. ACE2 receptor is highly expressed in various body organs like nasal and oral mucosa,

especially the tongue, salivary glands, lung, heart, ileum, kidney and bladder [9]. In lung, ACE2 was highly expressed on lung epithelial cells.

After getting attached to ACE-2, which is highly expressed in adult nasal epithelial cells, the virus undergoes local replication and propagation, along with the infection of ciliated cells in the conducting airways. [10]. Then, there is migration of the virus from the nasal epithelium to the upper respiratory tract which causes symptoms of fever, malaise and dry cough. About

one-fifth of all infected patients progress to next stage of disease and develop severe symptoms. [10].

The virus invades and enters the type 2 alveolar epithelial cells via the host receptor ACE-2, undergoes replication which releases multiple cytokines and inflammatory markers such as interleukins (IL-1, IL-6, IL-8, IL-120 and IL-12), tumour necrosis factor- $\alpha$  (TNF- $\alpha$ ), IFN- $\lambda$  and IFN- $\beta$ , CXCL- 10, monocyte chemoattractant protein-1 (MCP-1) and macrophage inflammatory protein-1 $\alpha$  (MIP-1 $\alpha$ ) causing 'cytokine storm' which further attracts neutrophils, CD4 helper T cells and CD8 cytotoxic T cells [11]

These cells fights against the virus also cause inflammation and diffuse alveolar damage eventually culminating in an acute respiratory distress syndrome. [11]

## **CLINICAL FEATURES**

The incubation period of COVID-19 is roughly 5–6 days, but can be up to 14 days. During this period, the infected individuals may not show any symptoms but can be contagious and transmit the virus to healthy individuals in the population. The common symptoms are fever, body aches, breathlessness, malaise and dry cough, can be categorised as mild, moderate or severe disease based on the severity. Some patients may also present with gastrointestinal symptoms such as abdominal pain, vomiting and loose stools. [12]

TABLE1 : SHOWING DIFFERENT STAGES IN COVID

STAGES	SYMPTOMS	RADIOLOGICAL FINDINGS
Asymptomatic	NO SYMPTOMS	Positive nasal swab test Normal chest X-ray
Mild	fever, body aches, breathlessness, malaise and dry cough abdominal pain, vomiting and loose stools.	Normal chest Xray
Moderate	Symptoms of pneumonia (persistent fever and cough) with normal oxygen saturation	Significant lesions on high- resolution CTchest
Severe	Pneumonia with reduction in oxygen saturationlevel (SpO <sub>2</sub> <92%),neurological manifestations such as acute cerebrovascular diseases, skeletal muscle injury and impaired consciousness	lesions on high-resolution CTchest
Critical	Acute respiratory distress syndrome, hypovolemic shock, coagulation defects, encephalopathy, heart failure and acute kidney injury	

### NASAL SYMPTOMS

Hyposmia and Anosmia can happen with COVID infected patients which lasts for more than 7 days . The main suspected mechanism is invasion of the olfactory receptors centrally or damage of the olfactory epithelium which leads to post olfactory loss. Anosmia is usually associated with frontal headache. The frontal headache could be due to an acute rhinosinusitis

with a mucosal inflammation due to SARS-CoV-2. Anosmia is seen in 68% to 85% of affected population. [13]

## **EAR SYMPTOMS .**

Patients with COVID-19 may present ear symptoms such as tinnitus and hearing loss. Kilic et al.(2020) concluded that sudden sensorineural hearing loss (SSNHL) may be one of the symptoms of COVID19 and can also be considered to be a neurologic symptom<sup>14</sup>. The reasons could be neuritis caused by viral involvement in the cochlear nerves, cochleitis due to viral involvement in the cochlea and perilymphatic tissues.<sup>13</sup>

## **ORAL SYMPTOMS**

### **DYSGEUSIA**

Dysgeusia can be an early symptom of COVID-19 infection with prevalence of 71% to 88.8%. Angiotensin-converting enzyme 2 (ACE2) receptors have been found in the epithelium of taste buds and salivary glands , resulting in salivary gland dysfunction with subsequent salivary flow impairment, in both quality and quantity, and the resultant dysgeusia as an early symptom in asymptomatic patients with COVID-19.<sup>15,16,17</sup>

A direct damage to nonneuronal cells in the olfactory epithelium where numerous ACE2 receptors are expressed can also result in taste disturbance. There can be a direct damage of ACE2-expressing cells of the taste buds or direct damage of any of the cranial nerves responsible for gustation (CN VII, IX, or X) especially Chorda tympani . Also, the oral mucosa is lined with ACE2 receptors, can trigger an inflammatory response, which leads to cellular and genetic changes that could alter taste ultimately lead to the development of taste

dysfunction. There could be tissue hypoxia in patients with COVID-19 which may also result in tissue injury leading to disturbance in taste sensation. Another possible mechanism may involve zinc, which has an important role in taste perception. Chelation of Zinc can happen through immune mechanisms result in acute hypozincemia leading to gustatory dysfunction. Finally, xerostomia can also causes alteration in taste preception.<sup>17</sup>

## **XEROSTOMIA**

Xerostomia or dry mouth syndrome has been linked with COVID-19 as most of the patients have xerostomia. It is a sign of dehydration which could occur secondary to underlying illness such as COVID-19. Also neuroinvasive and neurotropism potential of SARS-CoV-2 can also leads to Xerostomia. Angiotensin-converting enzyme (ACE2) receptor 2 in epithelial cells of the salivary gland are the primary site for coronavirus which leads to viral induced infection and inflammation causing xerostomia<sup>[18]</sup>.

## **BURNING MOUTH SYNDROME**

Burning mouth syndrome was also seen many COVID positive patients. Xerostomia along with gustatory dysfunction could have a strong association in causing Burning mouth syndrome. <sup>[19]</sup>

## **OPPORTUNISTIC INFECTIONS**

Also, COVID-19 acute infection, when treated with medications could potentially contribute to various oral lesions due secondary opportunistic fungal infections, recurrent oral herpes simplex virus (HSV-1) infection. There can be non-specific oral ulcerations, mucosal bullous eruptions, fixed drug eruptions, gingivitis as a result of the impaired immune system and/or susceptible oral mucosa. Geographic tongue has also been reported<sup>[20]</sup>



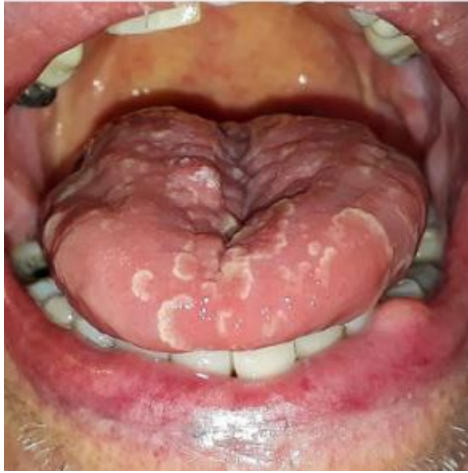

FIG 1 SHOWING GEOGRAPHIC TONGUE IN COVID INFECTED PATIENT

Source: Amorim dos Santos et al Oral mucosal lesions in a COVID-19 patient: New signs or secondary manifestations *International Journal of Infectious Diseases* 97 (2020) 326–3



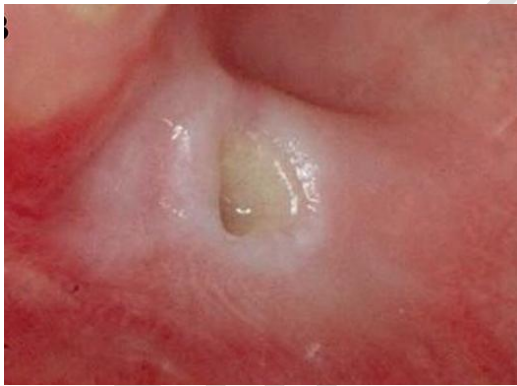

FIG 2 SHOWING ULCER IN BUCCAL MUCOSA

Source: Amorim dos Santos et al Oral mucosal lesions in a COVID-19 patient: New signs or secondary manifestations *International Journal of Infectious Diseases* 97 (2020) 326–3

## HYPERPIGMENTATION

There has also been hyperpigmentation in labial gingiva noted in asymptomatic covid positive patient. Immunoinflammatory processes leading to inflammatory mediators like prostaglandins, leukotrienes, cytokines (TNF alpha,IL-1) and inflammatory mediators, may play a role in this response and increased melanogenesis and cause hyperpigmentation. [21]



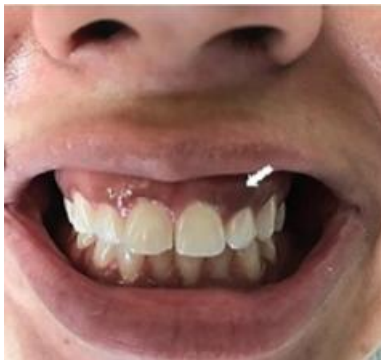

FIG 3 SHOWING PIGMENTATION IN GINGIVA IN COVID INFECTED PATIENT

Source : Corchuelo, F.C. Ulloa Oral manifestations in a patient with a history of asymptomatic COVID-19: Case report International Journal of Infectious Diseases 100 (2020) 154–157

## CONCLUSION

There can be a wide array of oral manifestations in covid 19 patients, some may be an initial sign of COVID without showing symptoms. A thorough examination of the oral cavity is recommended and should be practised for better understanding of pathobiology of these oral alterations.



## BIBLIOGRAPHY

1. Koichi Yuki□, Miho Fujiogi, Sophia Koutsogiannaki COVID-19 pathophysiology: A review *Clinical Immunology* 215 (2020) 108427
2. Li Q, Guan X, Wu P, et al. Early transmission dynamics in Wuhan, China, of novel coronavirus-infected pneumonia. *N Engl J Med* 2020;382:1199–207.
3. Zheng M, Gao Y, Wang G, et al. Functional exhaustion of antiviral lymphocytes in COVID-19 patients. *Cell Mol Immunol* 2020.
4. WHO corona virus disease(COVID 19) Dashboard
5. F.A. Rabi, M.S. Al Zoubi, G.A. Kasasbeh, D.M. Salameh, A.D. Al-Nasser, SARS-CoV-2and Coronavirus disease 2019: what we know so far, *Journal* 9 (2020).
6. Cascella M, Rajnik M, Cuomo A, et al., Features, evaluation and treatment coronavirus (COVID-19). *Stat pearls* [internet]. Treasure Island (FL): Stat Pearls Publishing, Jan 2020.
7. B.J. Bosch, R. van der Zee, C.A. de Haan, P.J. Rottier, The coronavirus spike protein is a class I virus fusion protein: structural and functional characterization of the fusion core complex, *Journal* 77 (2003) 8801–8811.
8. W. Li, M.J. Moore, N. Vasilieva, J. Sui, S.K. Wong, M.A. Berne, M. Somasundaran, J.L. Sullivan, K. Luzuriaga, T.C. Greenough, H. Choe, M. Farzan, Angiotensin-converting enzyme 2 is a functional receptor for the SARS coronavirus, *Journal* 426 (2003) 450–454.
9. X. Zou, K. Chen, J. Zou, P. Han, J. Hao, Z. Han, Single-cell RNA-seq data analysis on the receptor ACE2 expression reveals the potential risk of different human organs vulnerable to 2019-nCoV infection, *Journal*. (2020)
10. Sims AC, Baric RS, Yount B, et al. Severe acute respiratory syndrome coronavirus infection of human ciliated airway epithelia: role of ciliated cells in viral spread in the conducting airways of the lungs. *J Virol* 2005;79: 15511–24.
11. Xu Z, Shi L, Wang Y, et al. Pathological findings of COVID-19 associated with acute respiratory distress syndrome. *Lancet Respir Med* 2020; 8:420–2.
12. Guan WJ, Ni ZY, Hu Y, et al. Clinical characteristics of coronavirus disease 2019 in China. *N Engl J Med* 2020;382: 1708–20.
13. T. Klopfenstein et al. / New loss of smell and taste: Uncommon symptoms in COVID-19 patients in Nord Franche-Comte cluster, France *International Journal of Infectious Diseases* 100 (2020) 117–122
14. Osman Kilica Mahumut Thyayr, Could sudden sensorineural hearing loss be the sole manifestation of COVID-19? An investigation into SARS-COV-2 in the etiology of sudden sensorineural hearing loss *International Journal of Infectious Diseases* Volume 97, August 2020, Pages 208-211

15. Finsterer J., Stollberger C. Causes of hypogeusia/hyposmia in SARS-CoV-2 infected patients [e-pub ahead of print]. *J Med Virol*. <https://doi.org/10.1002/jmv.25903>, Accessed April 20, 2020
16. Noriaki Takeda, Tsukasa Takaoka. Zinc deficiency in patients with idiopathic taste impairment with regard to angiotensin converting enzyme activity *Auris Nasus Larynx* Volume 31, Issue 4, December 2004, Pages 425-428
17. Divya Vinayachandran, Saravana Karthikeyan. Is gustatory impairment the first report of an oral manifestation in COVID-19? *Oral Diseases*. 2020;00:1–2.
18. Jeyasakthy Saniasiaya. Xerostomia and COVID-19: Unleashing Pandora's Box. *Ear, Nose & Throat Journal* 1<sup>a</sup> The Author(s) 2020
19. Freni F, Meduri A, Gazia F, et al. Symptomatology in head and neck district in coronavirus disease (COVID-19): a possible neuroinvasive action of SARS-CoV-2. *Am J Otolaryngol*. 2020;41(5):102612
20. Amorim dos Santos et al. Oral mucosal lesions in a COVID-19 patient: New signs or secondary manifestations *International Journal of Infectious Diseases* 97 (2020) 326–3
21. Corchuelo, F.C. Ulloa. Oral manifestations in a patient with a history of asymptomatic COVID-19: Case report *International Journal of Infectious Diseases* 100 (2020) 154–157