

# ASSESSMENT OF B-AESCIN EFFECT IN STREPTOZOTOCIN INDUCED DIABETIC MODEL: DIABETIC HEPATOTOXICITY STUDY

## ABSTRACT

*Objective - Diabetic hepatotoxicity involves complex events which include kuffer cell activation, formation of reactive oxygen species, cytokines release (TNF- $\alpha$ , IL-1 $\beta$ ), and finally leads to hepatocyte death. " $\beta$ - Aescin showed anti-inflammatory, anti-oxidant, gastroprotective and anti-oedema properties. The present study investigated the protective effect of  $\beta$ - Aescin in streptozotocin induced diabetic hepatotoxicity.*

*Method - Female mice were divided into six groups, the first group served as the control, the second to fifth group received single ip dose of 90 mg/kg of STZ, the second group served as the untreated diabetic group, the third, fourth and fifth group received  $\beta$ - aescin intra-peritoneally at the dose of 0.9 mg/kg, 1.8 mg/kg and 3.6 mg/kg body weight respectively. The last sixth group was treated with 10 mg/kg glibenclamide i.p. for 14 days. Blood glucose level significant decrease in the  $\beta$ -aescin was showed as compared to the control group. "*

*Result - A significant increase of blood glucose level was observed in high and mid dose of  $\beta$ - aescin (3.6 mg/kg and 1.8 mg/kg respectively), standard drug (glibenclamide 10 mg/kg) groups. ROS generation was evaluated for the acute toxicity in liver tissue. Streptozotocin group showed more ROS generation in comparison to  $\beta$ - aescin group. Serum biochemical markers showed a significant decrease in  $\beta$ - aescin treated diabetic mice compared to untreated diabetic mice. Histopathological evaluation showed severe changes in untreated diabetic liver tissue marked by large number of inflammatory cells such as lymphocytes along with hepatic sinusoidal inflammation and hepatocyte necrosis whereas treated diabetic mice with  $\beta$ - aescin showed reduction in hepatotoxicity marked by regeneration changes of hepatocytes and mildly hepatocyte degeneration.*

*Conclusion - In the study,  $\beta$ - aescin showed beneficialeffects on the efficient properties of the liver and microscopic improvements in diabetic hepatotoxicity.*

**Keywords:**  $\beta$ - aescin, Diabetic hepatotoxicity, hepatic sinusoidal inflammation, Streptozotocin.

## 1. INTRODUCTION

Hepatotoxicity of Antidiabetic Drugs. This type of diabetes is prevalent in 5% to 10% of the diabetic population and is generally diagnosed in children.1 Type 2 diabetes is a result of insulin resistance (a condition in which the body cannot properly use insulin). This type of diabetes is more prevalent and is generally diagnosed in adults. Hepatotoxicity did not receive as much attention as other prevalent complications (i.e., cardiopathy, retinopathy, nephropathy) until hepatotoxicity of antidiabetic drugs emerged as a common clinical complication. Phytochemicals derived from natural plants have been used commonly for the prevention or treatment of different diseases due to the extended belief of their therapeutic properties and safety [7]. Diabetic hepatotoxicity involves complex events which include kuffer cell activation, formation of reactive oxygen species and infiltration of neutrophil, cytokines release (TNF- $\alpha$ , IL-1 $\beta$ ), and finally leads to hepatocyte death [1].  $\beta$ -Aescin is the active principle obtained from Aesculus hippocastanum (Hippocastanaceae), has shown anti- inflammatory, anti-edematous, venotonic properties [2,3], chronic venous insufficiency and associated ulceration, post-operative oedema and hemorrhoids [4,5]. Recently it has been reported that it inhibiting the immigration of inflammatory cells and reduces liver damage by decreasing the ALT, AST, TNF- $\alpha$ , IL-1 $\beta$ , II-HSD2 [6]. In this study, we investigated the hepatoprotective of  $\beta$ -Aescin in animal model of Streptozotocin diabetes- induced liver damage.

## 2. MATERIALS ANDMETHODS

## **2.1 Drugs and Chemicals**

Alpspure Life Sciences Private Limited, Delhi, provided beta aescin (95 percent) oral organization (India). Streptozotocin was procured from Central Drug House Pvt. Ltd, Delhi (India), Carboxy methylcellulose sodium (CMC) was procured from Central Drug House Pvt. Ltd, Delhi (India), "Ethanol was procured from Central Drug House Pvt." Ltd, Delhi (India), DPX mountant was procured from Sisco Research Laboratories Pvt. Ltd, and Glibenclamide was Central Drug House Pvt. Ltd., Delhi, supplied the isopropyl alcohol (India). Dr. Morepen glucoone was used to check the instant glucose (Morepen Laboratories Ltd). All of the chemicals and biochemical agents is analytical grade and used in freshly formulated solutions.

## **2.2 Animals**

Animal studies were conducted in accordance with the international guidelines and protocol approved by institutional animal ethical committee 1362/PO/Re/S/18/CPCSEA Adult Female Swiss albino mice [(Mus musculus), 20-25g (~5 weeks)] were utilized for the examination. All animals were housed in experimental rooms with controlled temperature ( $23\pm 2^{\circ}\text{C}$ ), humidity (60-70%) and standard 12 hours day/night cycle. Mice were maintained on a standard pellet diet (Hindustan lever cow pellet) and water ad libitum.

## **2.3 Induction of diabetes**

Diabetes was induced in mice by a single intra-peritoneal injection of streptozotocin (90 mg/kg bwt.) with prior a dose of nicotinamide (120 mg/kg) in normal saline while control group were received only normal saline <sup>[15]</sup>. Animals showed hyperglycemia were selected and grouped (n =6, uniformly distributed over glucose levels ~250 mg/dl) to start the experiments.

## **2.4 Experimental Design**

Following four weeks of diabetes induction, diabetic mice were split into six classes (G1 to G6), along of five to six species. The mice in Group 1 (G1) obtained normal saline as a control. Group 2 (G2) diabetic mice were not given any medications and acted as streptozotocin-induced diabetic mice. - aescin was administered intraperitoneally to mice in groups 3, 4, and 5 (G3, G4, and G5) at doses of 0.9 mg/kg, 1.8 mg/kg, and 3.6 mg/kg body weight, respectively. G6 mice were given 10 mg/kg glibenclamide intraperitoneally for 14 days. A 0.5 percent CMC solution was provided to mice in the non-diabetic and diabetic control classes. - aescin was dissolved in a CMC (Carboxy Methyl Cellulose) solution comprising 1 percent w/v CMC [8]. An i.p. injection of ketamine was used to anesthetize the mice at the conclusion of the trial.

## **2.5 Blood glucose level estimation**

A Dr. Morepen Glucoone glucometer was used to test blood glucose levels in tail vein blood prior to diabetes induction (Morpen laboratories Ltd.). The value  $>600$  mg/dL registers as 'HI' in the range 20-600 mg/dL. The concentration of 'HI' was measured at 600 mg/dL. Blood glucose and animal wellbeing were tested three times a week after the streptozotocin injection. As blood sugar levels approached 250 mg/dL, diabetes was diagnosed. To minimize fluctuations in blood glucose levels, all blood glucose tests were taken in the fed state early in the afternoon.

## **2.6 Assessment of serum biochemical parameters**

Swiss mice were distributed in different groups of five animals each. Behavior, clinical signs and mortality were monitored at 30 min, 1h, 2h, 4h and 8h intervals post dosing on the first day and at least

once a day for the next 14 days. Serum was collected on 15<sup>th</sup> day for the evaluation of the biochemical changes and mortality at 15<sup>th</sup> day was recorded. Serum levels of Alkaline phosphatase (ALP), Aspartate aminotransferase (AST), Alanine aminotransferase (ALT), Total bilirubin (Tbil) and albumin (ALB) were assessed using Fujifilm biochemical instrument.

### ***2.7 Histopathological examination of liver tissue***

A histopathological analysis of liver tissue was carried out to determine inflammatory lesions. On day 15, the animals were anesthetized (Ketamine 0.2 mg/kg) and the liver was checked for any gross pathological shifts. The liver tissue was established and then extracted from the body of the animal; their weight was registered. The liver tissue was held at room temperature for 72 hours in a 10% formal saline solution. The liver tissue was formalin fixed and dehydrated in an ethanol gradient before being deposited in paraffin blocks. These blocks were deparaffinized, rehydrated, and stained with hematoxylin and eosin after being sliced into 4 m thin pieces (H & E). The stained slide pieces were then analyzed using a light microscope.

### ***2.8 ROS (Reactive Oxygen Species) generation***

To obtain a homogeneous cell suspension, liver tissue samples were homogenized in lysis buffer on ice. The composition of the tissue samples was then standardized using BCA protein estimation [14]. DCF-DA is oxidized by ROS, resulting in a fluorescent DCF compound. The degree of ROS is shown by the fluorescent strength of DCF. For 30 minutes at 37°C in the dark, an equivalent number of tissue samples were incubated with 25M of DCF-DA. At excitation: 485 nm and emission: 520 nm, DCF fluorescence was measured using a plate reader (Fluostar Omega, BMG).

### ***2.9 Statistical analysis***

Statistical analysis in all the above studies was performed using Graph Pad Prism software. All results were expressed as mean  $\pm$  S.D. Data were analyzed using one-way analysis variance (ANOVA), and followed by Dennet's multiple comparison tests. Value  $P < 0.05$  and below were considered significant.

## **3. RESULT**

### ***3.1 Induction of diabetes in mice***

The result indicated the successful induction of type-2 diabetes in mice. The blood glucose was recorded after 7 to 14 days after the last treatment. The significant increase in glucose level was found 150 to 210 mg/dl, whereas decreases in body weight were also found in type-2 diabetes as shown in figure 1.

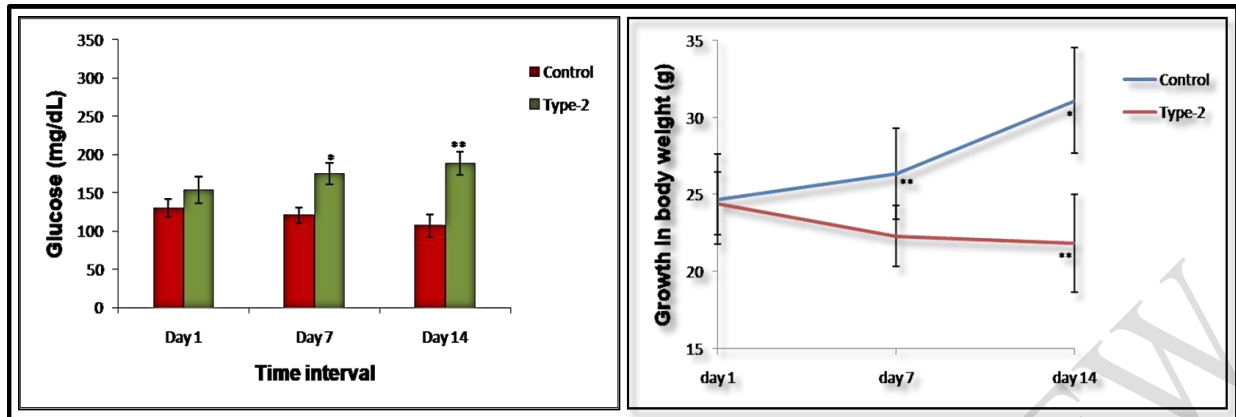

Figure 1: Induce blood glucose and reduce in body weight growth were found in type-2 diabetic mice group with compare to control group. Data were represented in mean  $\pm$  SD; \*, \*\* denotes statistically significant difference at  $p < 0.05$ ,  $p < 0.01$  as compared to control respectively.

### 3.2 Blood glucose levelestimation

Asignificantincreaseinbloodglucoselevel showedinfastedmiceduetotheinductionof streptozotocin in all groups as estimated before the treatment of  $\beta$ - aescin group. A significant decrease in the  $\beta$ - aescin was showed as compared to the control group, as shown in the figure 2. A significant increase of blood glucose level was observed in high and mid dose of  $\beta$ - aescin (3.6 mg/kg and 1.8 mg/kg respectively), standard drug (glibenclamide 10 mg/kg)groups.

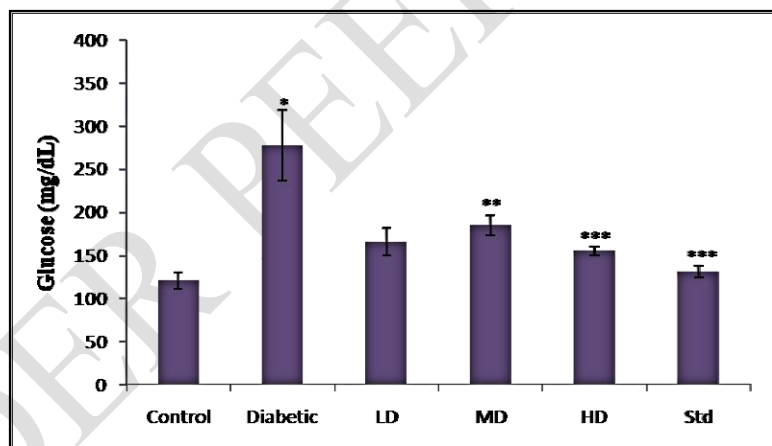

Figure 2. Blood glucose level in female swiss mice. LD- Low Dose; MD-Mid Dose; HD- High Dose; Data were represented in mean  $\pm$  SD; n=5 animals per each group; \*, \*\*, \*\*\* denotes statistically significant differences at  $p < 0.05$ ,  $p < 0.01$  and  $p < 0.001$  as compared to control respectively.

### 3.3 ROS(ReactiveOxygenSpecies)Generation

ROS generation was evaluated for the acute toxicity in liver tissue. The treatment of  $\beta$ - aescin and Glibenclamide after the induction of diabetes was compared to positive control (Streptozotocin) group and control group. Streptozotocin group showed more ROS generation in comparison to  $\beta$ - aescin as shown in figure 3. An astonishing high generation of free radicals was found in liver tissue at the low dose ( $p < 0.05$ ) and high dose ( $p < 0.01$ ) of  $\beta$ - aescin as compared to controlgroup.

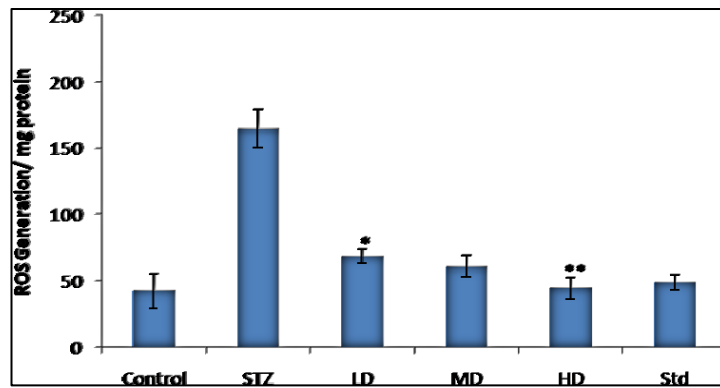

Figure. 3. ROS generation in liver tissue. STZ- Streptozotocin, LD- Low Dose, MD- Mid Dose, HD- High Dose, Std- Standard Drug. Data were represented in mean  $\pm$  SD;  $n=5$  animals per each group; \*, \*\* denotes statistically significant differences at  $p < 0.05$ ,  $p < 0.01$  as compared to control respectively.

### 3.4 Alteration in serum biochemical parameters

The Biochemical analysis of serum showed an increased ALP, ALT, AST, Albumin and Total bilirubin level in diabetic group (G2) as compared to control group (G1). In previous literatures it was showed that mice were received single dose of STZ showed an increase in glucose, AST and ALT levels [12]. It was also revealed in the present study. In high dose of  $\beta$ - aescin (G5) showed decrease effect in the level of ALP, ALT, AST and Total bilirubin. The mid dose of  $\beta$ - aescin (G4) showed an elevated level of ALP and ALT.

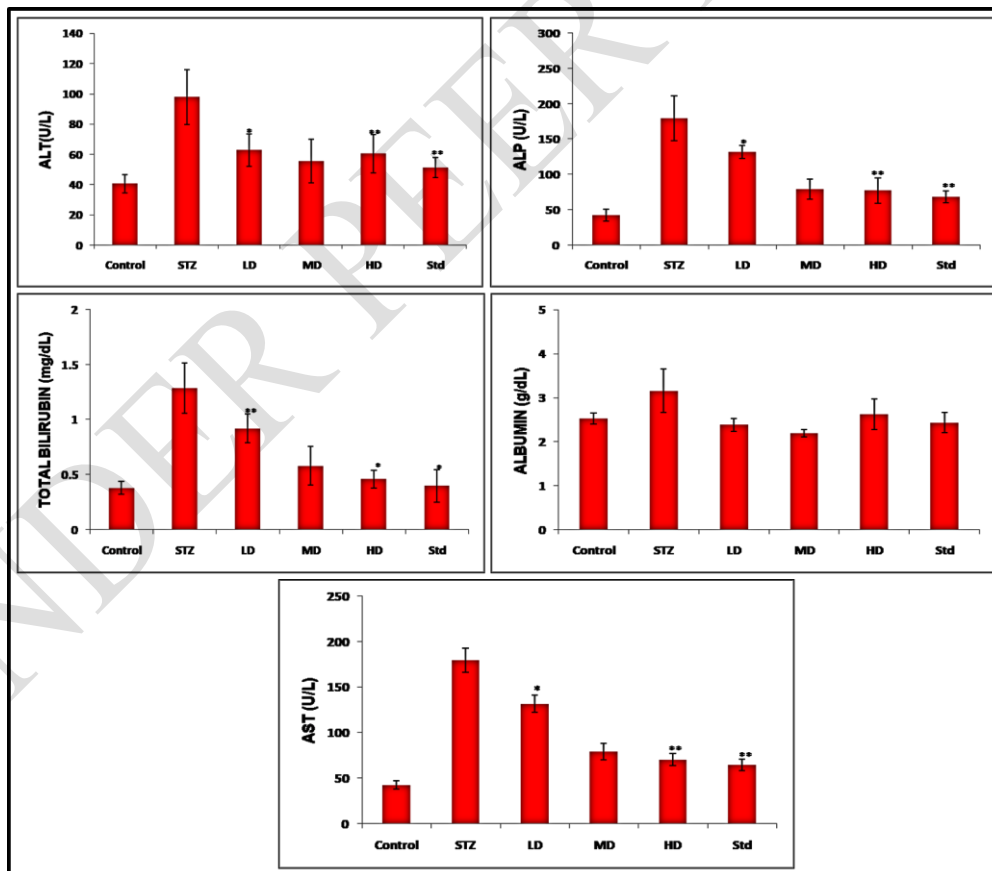

Fig. 4. Alteration in serum hepatotoxic biomarkers in swiss mice after repeated 14 days treatment. Data were represented as mean  $\pm$  SD;  $n=5$  animals per groups; \*, \*\* denotes statistically significant differences at  $p < 0.05$ ,  $p < 0.01$  as compared to control respectively. STZ-

*Streptozotocin, LD- Low Dose, MD- Mid Dose, HD- High Dose, Std- Standard Drug.*

### **3.5 Histopathological evaluation**

The expression of hepatotoxic markers, some histopathological changes were observed in animals treated with  $\beta$ - aescin, standard drug and streptozotocin. H & E staining of liver sections showed various inflammatory cells and hepatocyte necrosis in streptozotocin group, mild hepatocyte degeneration in mid dose of  $\beta$ - aescin and marked regeneration changes of hepatocytes in high dose of  $\beta$ - aescin and standard treated group.



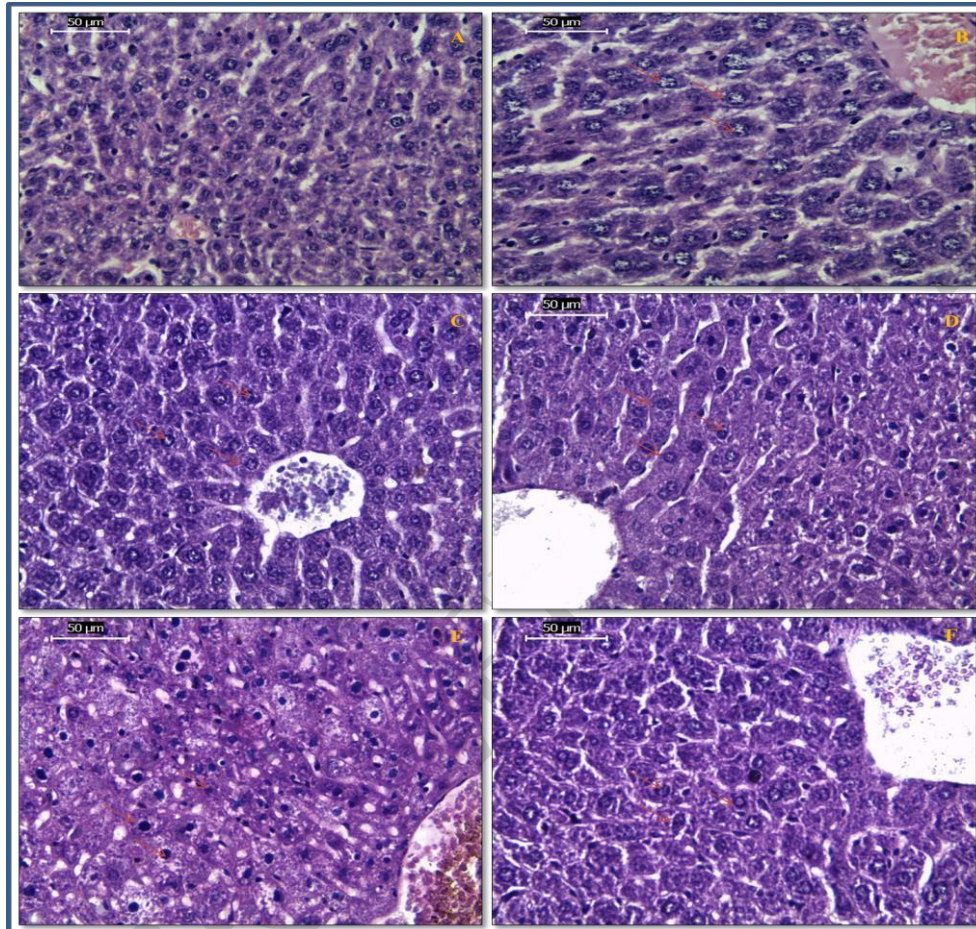

*Fig. 5. Histopathological evaluation of liver tissue of female Swiss mice at (H & E, x100) (A) Normal control; (B) STZ control; (C)  $\beta$ - aescin 0.9 mg/kg treated; (D)  $\beta$ - aescin 1.8 mg/kg treated; (E)  $\beta$ - aescin 3.6 mg/kg treated; (F). Glibenclamide 10 mg/kg treated.*



**Table 1. Histopathological changes in liver of mice treated with  $\beta$ - aescin**

Groups	Observations	Score
Normal control	No changes show in liver tissue	0
STZ control	Various number of inflammatory cells such as lymphocytes along with hepatic sinusoidal inflammation and hepatocyte necrosis	+++
$\beta$ - aescin 0.9 mg/kg treated	Less congestion of inflammatory cells and hepatocyte necrosis	++
$\beta$ - aescin 1.8 mg/kg treated	Mildly hepatocyte degeneration	+
$\beta$ - aescin 3.6 mg/kg treated	Marked regenerative changes of hepatocytes	*
Glibeclamide 10 mg/kg treated	Area of regeneration and dark nucleus	*

0: indicates no score is evaluated.

+++ (Severe) indicates when  $\geq 50\%$  area of liver is affected by inflammatory cells and necrotic lesions. ++ (moderate) indicates when 25-50% area of liver is affected by inflammatory cells and necrotic lesions.

+ (mild) indicates when  $\leq 25\%$  area of liver is affected by inflammatory cells and necrotic lesions.

\* indicates when regenerating area and eminent nucleus has been observed.

#### 4. DISCUSSION

Type-2 diabetes is a multi-organ, multi-factorial condition characterized primarily by insulin resistance, hyper insulinaemia and  $\beta$ -cell dysfunction, which ultimately leads to  $\beta$ - cell failure [13]. Aescin showed positive effects on blood glucose homeostasis and histology of  $\beta$ - cell of pancreatic islets (Islet of Langerhans) [20]. A well-known diabetogenic agent i.e. Streptozotocin is exerting cytotoxic action on pancreatic beta cells and liver tissue [21]. Streptozotocin produced rapid and irreversible necrosis of cells, partially damage islets, triggering an inflammatory process causes macrophages and lymphocyte infiltration followed by insulin deficiency. Many studies revealed that mice that received single dose of STZ showed an increase in glucose, AST and ALT levels [12]. The serum ALP, AST and ALT were selected for monitoring liver damages as they are good indicators of hepatic dysfunction [18]. In our study revealed that on administration of STZ there was an increase in serum hepatotoxic biomarkers and the high dose of  $\beta$ -aescin (3.6 mg/kg) showed decrease effect in the level of ALP, ALT, AST and Total bilirubin. Aldehydes generated endogenously during lipid peroxidation contribute to the pathologic effects associated with the oxidative stress in cells and tissue [12]. In present study we assessed that serum glucose level was attenuated after the administration of  $\beta$ - aescin in streptozotocin induced hepatotoxicity in mice. Results of the  $\beta$ - aescin group were comparable with that of the glibenclamide administered group for further validating the beneficial effect of  $\beta$ - aescin. In previously literatures it was reported that  $\beta$ - aescin showed hepatoprotective effect in CCl<sub>4</sub> induced hepatotoxicity in rats [8]. Aescin also showed anti-inflammatory, anti-oxidant, gastroprotective and anti-oedema properties [9]. Aescin also showed protective effect on acetaminophen induced hepatotoxicity via inhibition of ERK signaling pathway [10].  $\beta$ - aescin is a triterpenoid saponin obtained from the seeds of horse chestnut [11].  $\beta$ - aescin is principally made up of aescin Ia and aescin Ib [19]. In the present study, administration of single dose of STZ caused severe histopathological changes represented by various number of inflammatory cells such as lymphocytes along with hepatic sinusoidal inflammation and

hepatocyte necrosis, “where as few literatures revealed that STZ also played an important role in dilation of veins, loss of usual arrangement of hepatocytes and accumulation of lipid droplets in the cytoplasm of hepatocyte<sup>[22]</sup>.” In our study administration of 3.6mg/kg  $\beta$ -aescin for 14 days revealed the reduction of hepatotoxicity in diabetic mice STZ induced marked by regeneration of hepatocyte cells and no inflammatory cells were presented.

## 5. CONCLUSION

The present study aimed to investigate the effect of  $\beta$ - aescin in STZ induced diabetic mice. The finding suggests that  $\beta$ - aescin has protective effect on STZ induced diabetic hepatotoxicity by reducing glucose level and reduce oxidative stress in liver.

### COMPETING INTERESTS DISCLAIMER:

Authors have declared that no competing interests exist. The products used for this research are commonly and predominantly use products in our area of research and country. There is absolutely no conflict of interest between the authors and producers of the products because we do not intend to use these products as an avenue for any litigation but for the advancement of knowledge. Also, the research was not funded by the producing company rather it was funded by personal efforts of the authors.

## REFERENCES

- [1]. Zeng H, Liu Z. Atorvastatin induces hepatotoxicity in diabetic rats via oxidative stress, inflammation, and anti-apoptotic pathway. *Medical science monitor: international medical journal of experimental and clinical research*. 2019; 25:6165.
- [2]. Elmas O, Erbas O, Yigitturk G. The efficacy of *Aesculus hippocastanum* seeds on diabetic nephropathy in a streptozotocin-induced diabetic rat model. *Biomedicine & Pharmacotherapy*. 2016 Oct 1; 83:392-6.
- [3]. Vašková J, Fejerčáková A, Mojžišová G, Vaško L, Patlevič P. Antioxidant potential of *Aesculus hippocastanum* extract and escin against reactive oxygen and nitrogen species. *Eur Rev Med Pharmacol Sci*. 2015 Jan 1;19(5):879-6.
- [4]. Braga P, Marabini L, Wang Y, Lattuada N, Calò R, Bertelli A, Falchi M, Dal Sasso M, Bianchi T. Characterisation of the antioxidant effects of *Aesculus hippocastanum* L. bark extract on the basis of radical scavenging activity, the chemiluminescence of human neutrophil bursts and lipoperoxidation assay.
- [5]. Sirtori CR. Aescin: pharmacology, pharmacokinetics and therapeutic profile. *Pharmacological Research*. 2001 Sep 1;44(3):183-93.
- [6]. Idris S, Mishra A, Khushtar M. Phytochemical, ethnomedicinal and pharmacological applications of escin from *Aesculus hippocastanum* L. towards future medicine. *Journal of Basic and Clinical Physiology and Pharmacology*. 2020 Jul 10;1(ahead-of-print).
- [7]. Bacanlı M, Dilsiz SA, Başaran N, Başaran AA. Effects of phytochemicals against diabetes.
- [8]. *Advances in food and nutrition research*. 2019 Jan 1; 89:209-38.
- [9]. Singh H, Sidhu S, Chopra K, Khan MU. The novel role of  $\beta$ -aescin in attenuating CCl<sub>4</sub>-induced hepatotoxicity in rats. *Pharmaceutical biology*. 2017 Jan 1;55 (1):749-57.
- [10]. Yang Y, Wang L, Yuan M, Yu Q, Fu F. Anti-Inflammatory and Gastroprotective Effects of Escin. *Natural Product Communications*. 2020 Dec 1;15 (12):1934578X20982111.
- [11]. Lee HC, Yu HP, Liao CC, Chou AH, Liu FC. Escin protects against acetaminophen-induced liver injury in mice via attenuating inflammatory response and inhibiting ERK signaling pathway. *American journal of translational research*. 2019;11 (8):5170.



- [12]. Sirtori CR. Aescin: pharmacology, pharmacokinetics and therapeutic profile. *Pharmacological Research*. 2001 Sep 1;44(3):183-93.
- [13]. Aldahmash BA, El-Nagar DM, Ibrahim KE. Attenuation of hepatotoxicity and oxidative stress in diabetes STZ-induced type 1 by biotin in Swiss albino mice. *Saudi journal of biological sciences*. 2016 Mar 1;23(2):311-7.
- [14]. Alawam K. Application of proteomics in diagnosis of ADHD, schizophrenia, major depression, and suicidal behavior. *Advances in protein chemistry and structural biology*. 2014 Jan 1; 95:283-315.
- [15]. Pandey VK, Mathur A, Khan MF, Kakkar P. Activation of PERK-eIF2 $\alpha$ -ATF4 pathway contributes to diabetic hepatotoxicity: Attenuation of ER stress by Morin. *Cellular signalling*. 2019 Jul 1; 59:41-52.
- [16]. Khan H, Singh RD, Tiwari R, Gangopadhyay S, Roy SK, Singh D, Srivastava V. Mercury exposure induces cytoskeleton disruption and loss of renal function through epigenetic modulation of MMP9 expression. *Toxicology*. 2017 Jul 1; 386:28-39.
- [17]. Johnston DE. Special considerations in interpreting liver function tests. *American family physician*. 1999 Apr 15; 59 (8):2223.
- [18]. Dudek-Makuch M, Studzińska-Sroka E. Horse chestnut-efficacy and safety in chronic venous insufficiency: an overview. *Revista Brasileira de Farmacognosia*. 2015 Oct; 25 (5):533-41.
- [19]. Shaikh S, Malik F, Uqaili AA. Effect of Aescin on  $\beta$ -cell physiology in fructose fed rat model. *Annals of PIMS-Shaheed Zulfiqar Ali Bhutto Medical University*. 2020 Apr 28; 16 (1):15-9.
- [20]. Szkudelski T. Streptozotocin–nicotinamide-induced diabetes in the rat. Characteristics of the experimental model. *Experimental biology and medicine*. 2012 May; 237 (5):481-90.
- [21]. Zafar M, Naqvi SN, Ahmed M, Kaimkhani ZA. Altered Liver Morphology and Enzymes in Streptozotocin Induced Diabetic Rats. *International Journal of Morphology*. 2009 Sep 1; 27 (3).