Conservative Management of a Hollow Viscus Perforation in a Covid-19 Positive Patient

S.S. Bhattacharjee¹, Greeshma Suresh¹ and B. R. Arun¹

¹Department of General Surgery, Silchar Medical College & Hospital, Silchar, India.

ABSTRACT

Background: Spontaneous perforation of hollow viscous, following prolonged periods of fasting is usually seen in the first part of the duodenum. Surgical treatment is <u>thegoldthe gold standard</u> therapeutic option. Mortality of <u>around 8 to 25</u> % is seen and is usually associated with delayed diagnosis due to vague symptoms or due to delayed presentation. Several reports have <u>beenhave been</u> published on the conservative management of duodenal perforation. <u>Aim:</u> Here, we present a case with suspected duodenal perforation with Covid19 positive status, at Silchar Medical College, Assam, India.

Case presentation: Here, we present a 45 year old hypertensive male with acute onset of pain abdomen, nausea and abdominal distension for two days, in hemodynamic shock, diagnosed to be a case of hollow viscus perforation, suspected to be duodenal perforation with Covid19 positive status. He was resuscitated and managed conservatively with Ultrasonography guided insertion of a tube drain and symptomatic management of Covid19 was done.

Result: Full recovery of the patient after a period of 21 days hospital stay and uneventful discharge from the hospital followed.

Conclusion: Prompt drainage of secretions and prevention of <u>accumulation of accumulation of</u> septic foci, under the cover of antibiotics, and acid suppressants is an alternative to surgical therapy in a case of duodenal perforation with Covid 19 positive <u>status with status with inoperability due to</u> hemodynamic unstability.

Keywords: Duodenal perforation; gastric perforation; nonoperative management; COVID19.

Abbreviations: NR (not recordable)

1. BACKGROUND

Duodenal perforation may occur due to a variety of causes including peptic ulceration, iatrogenic. trauma etc., and is associated with high mortality rates due to delayed presentation and diagnosis. The investigation of choice is CECT (Contrast Enhanced Computed Tomography). Although Xray Plain Picture (erect view) of the abdomen with the bilateral domes of diaphragm shows air under the diaphragm [1,2], giving a diagnosis of the presence of a hollow viscus perforation, the drawback being, it is non-specific of the site and status of perforation. Although surgery is the mainstay of treatment, the treatment protocol is dependent on the cause of perforation, the site, the timing of presentation and the clinical patient. Conservative condition of the management seems feasible in cases of stable patients with sealed perforation [3-6] . even

though majority of the patients require surgery in acute presentation or due to peritonitis and sepsis [9].

2. CASE REPORT

A 45 year old hypertensive male presented to the emergency room with pain abdomen, nausea for two days and distension of abdomen and drowsiness for one day. He had been on religious fasting for a period of 22 days, prior to the presentation. On examination, we found him to be disoriented, drowsy with Blood pressure (BP), pulse rate (PR), oxygen saturation (sPO2) not recordable, Chest was bilaterally clear, Cardiovascular examination- no abnormality detected, Glasgow Coma Scale (GCS) was 14/15 ($E_4V_4M_5$). On per-abdominal examination, generalized distension and rigidity was noted over the entire abdomen (Fig. 1), Peristaltic

Formatted: English (United Kingdom)

Comment [D1]:	
 Please recheck for sp 	elling and grammar
mistakes.	
 Authors please go th 	•
guidelines in SDI and	AJCRS web sites.
Formatted: English (I	Jnited Kingdom)
Formatted: English (I	Inited Kingdom)
Cindeccal English (Jiileu Kiiguoiii)

Formatted: Font: 11 pt, English (United Kingdom)
Formatted: English (United Kingdom)

Formatted: English (United Kingdom)

Formatted: English (United Kingdom)

Formatted: English (United Kingdom)

Comment [D2]:

Replace with fresh keywords 4-8 in numbers in MeSH terms in alphabetical order other than those mentioned in the title.

Formatted: English (United Kingdom)

Formatted: English (United Kingdom)

Formatted: Font: 11 pt, English (United Kingdom)

Formatted: English (United Kingdom)

Formatted: Font: 11 pt, English (United Kingdom)

Formatted: English (United Kingdom)

Comment [D3]:

 In text citations of references must be within square brackets before punctuation in the order of their first appearance in the main text

Formatted: English (United Kingdom)

Formatted: English (United Kingdom)

sounds could not be heard. Digital per-rectal examination was suggestive of a collapsed rectum with finger stained with mucous, no other abnormalities were detected.

Immediate resuscitation was started with two large gauze iv/V, bore cannulas, IV-crystalloids 2litres were administered at 20ml/kg/hr after an initial fluid bolus of 500mL. The initial urine output on per-urethral catheterisation was nil, which gradually improved to 230ml after 2hrs. Under Intensive Care monitoring, Infusion NoradrenalineNoradrenalin, was started in 500ml Normal Saline in one channel at 10-12drops/min. Seeina no improvement in the hemodynamicshemodynamic, of the patient, inj dobutamine was added to 500ml Normal saline at 12-18drops/min. A nasogastric tube was inserted for decompression of the bowel and to remove additional gastrointestinal secretions. Simultaneously a bedside Ultrasonography was done which suggested the presence of moderate debrigenousseptated fluid collection in the peritoneal cavity, parasplenic and subhepatic regions with multiple intra-peritoneal air-foci. Bedside X-ray plain picture (erect) of the abdomen was obtained which was suggestive of air under the domes of the diaphragm, suggestive of a hollow viscus perforation. His blood routine picture has been shown in Fig. 2. Due to the ongoing Covid 19 pandemic, a routine nasopharyngeal swab for RT-PCR was also done, which came positive.

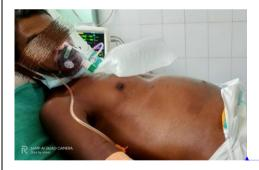

(Fig. 1. Presentation with distention and pain abdomen)

There was no improvement in his hemodynamic status, he was continued on vasopressors, injectable antibiotics (Meropenem 1gm iv 12-hrly), iv proton pump inhibitors (Pantoprazole 40mg iv 12hrly), infusion paracetamol (100ml iv 12-hrly). Anaesthesia consultation was done to operate upon the patient but we were advised

against surgical intervention due to the poor hemodynamic state. After a wait of 48 hours, an Ultrasonography guided percutaneous insertion of a 20Fr tube drain was done on the bedside, under local anaesthesia, so as to remove the septic foci from the body as a temporary measure (Fig. 2). The aspirate from the drain was sent for culture and sensitivity. The fluid was sensitive to Meropenem, which was continued further for his treatment. He was started on TPN through a central venous line. He was also infused with human albumin 1 unit daily.

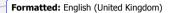

Fig. 2. Ultrasonography guided placement of per-cutaneous drain

Gradually, the patient showed clinical improvement (Table 1). His blood picture improved (Table 2), his abdominal distension decreased. By the 4th day since presentation, he had passed flatus, and the 24hours drain output had started to plateau. After consultation with some of the senior most surgeons, it was decided that the patient be continued on conservative management [3,5] suspecting a sealed perforation [5,6]. By day 6 his drain output had started to decrease. The nasogastric tube aspirate had decreased to nil. He was passing and had passed few pellets of old foul smell, dark brown fecesfaeces. Clinically, it was concluded that the perforation had begun to heal spontaneously. As per the prevalent protocols for Covid19, he was given symptomatic treatment only, which included Oxygen inhlationinhalation, to which heresponded he responded well. He was continued on TPN while infusion of human albumin was stopped on day 7. On day 10, he was started on sips of oral fluids, which he tolerated very well, with no change in the drain output and no distension of abdomen was noted.

Formatted: English (United Kingdom) Formatted: English (United Kingdom) Formatted: English (United Kingdom)

Formatted: English (United Kingdom)

Formatted: English (United Kingdom)

Formatted: English (United Kingdom)
Formatted: English (United Kingdom)

The oral fluid intake was gradually increased over a period of 4 days and a trial of semi-solid diet was given. The patient tolerated that very well. On day 15, he was started on solid diet, as small frequent meals. He responded well. By this time he had tested negative for COVID19by RTPCR. He was then shifted to the general ward. The percutaneous drain was removed on day 17. He was kept under observation for a period of 3 more days, while being provided physiotherapy as he was bedridden for more than a period of 2 weeks, he had started to develop muscular atrophy. Though he was a known case of hypertension, his blood pressure did not rise above the normal range for his age post recovery. He was advised to follow-up for this Blood pressure and was givenlifestylegiven lifestyle modification advises for the same. On day 21, he was discharged uneventfully, after full recovery.

3. DISCUSSION

In cases with prolonged periods of fasting [7,8], chronic alcohol abuse, spontaneous peptic ulcer perforation is seen in the first part of the duodenum. Duodenal perforation is <u>not</u> a rare one but lethal condition <u>due to peritonitis and sepsis [9]</u>, with a varied range of mortality(8-25%) [10]. In cases with prolonged periode of fasting [7,8], chronic alcohol abuse, spontaneous peptic ulcer perforation is seen in the first part of the duodenum. The duodenal perforation can be free or contained. Free perforation occurs with bowel content leaking freely into the peritoneal cavity whereas, contained perforation occurs when the surrounding organs wall off the

area. The area. The god standard investigation for the diagnosis of a hollow viscus perforation is a CECT Abdomen. But, there are studies which have suggested the use of X-Ray Plain picture [14,2] of the abdomen, Ultrasonography [4] of the abdomen for the diagnosis of a hollow viscus perforation. A few cases of hollow viscus perforation with Covid19 positive status with successful conservative management have been reported [11]. Earliest case of duodenal perforation was described by Muralto in 1688 and reported by Lenepneau [12]. Taylor's method (1946) [13] conservative for management of perforated ulcer repair consisted of nasogastric aspiration, fluid resuscitation, iv broad spectrum antibiotics, and antisecretory drugs with meticulous clinical and biochemical monitoring of the patient [1214]. The first successful surgical repair was reported in 1929 by Dean [15]. The treatment protocol shifted from conservative to open and later to laparoscopic repair with primary repair and placement of an omental (Graham's) patch (14-17). The advancement in the treatment modalities has reached up to endoscopic placement of clips, metallic stents over the perforation. The conservative management [13] is limited to delayed presentations with sealed perforations with hemodynamic stability or in old patients with uncontrolled comorbid co morbid conditions, moribund patients in shock [18,19]. A few eases of hollow viscus perforation with Covid19 positive status with successful conservative management have been reported [11].

Table 1. Progressive clinical picture

Day	Mean BP (mm Hg)	<i>Mean Pulse rate</i> (beats/min)	Oxygen saturation	Drain output	Nasogastric tube aspirate	Urine output	
2,			(sPO ₂ %)	(mL)	(mL)	(mL)	
1	NR	NR	NR	-	500	300	Formatted:
2	NR	52	86	-	1300	700	Formatted:
3	NR	94	83	900	700	1400	Formatted:
4	58/34	96	88	1100	400	1700	Formatted:
5	72/48	88	90	1300	350	2200	Formatted:

3

Formatted: English (United Kingdom)

Formatted: English (United Kingdom)

Kingdom)
Formatted: English (United Kingdom)
Formatted: English (United Kingdom)
Formatted: English (United Kingdom)
Formatted: English (United Kingdom)
Formatted: Font: 11 pt, English (United Kingdom)
Formatted: English (United Kingdom)
Formatted: English (United Kingdom)

mattad. East, 11 pt. English (Upitad

Formatted: English (United Kingdom) Formatted: English (United Kingdom) Formatted: English (United Kingdom)

Formatted: English (United Kingdom)

Formatted: English (United Kingdom)

English (United Kingdom)
 English (United Kingdom)
 English (United Kingdom)
 English (United Kingdom)
 English (United Kingdom)

6	84/62	86	90	1200	350	2400
7	90/68	86	92	1100	250	3400
8	96/72	84	93	1400	100	3300
9	98/78	84	96	1350	30	3000
10	102/78	86	98	1100	-	3200
11	104/76	82	98	1000	-	2800
12	110/78	84	98	800	-	2200
13	108/78	88	98	400	-	3200
14	112/80	86	97	200	_	3000
15	110/78	82	98	100	-	2800
16	108/74	84	98	50	-	2700
17	114/78	80	99	10	-	3200
18	112/78	78	98	-	-	3000
19	110/80	80	98	_	_	2800
20	114/82	76	98	_	_	2800

	Day1	Day3	Day5	Day10	Day14	Day17	Day20
<mark>Hemoglobin</mark> Haemoglobin (gm%)	,12,	12.3	12.1	13.8	13.6	14.1	14.7
TLC (per cumm)	2960	11970	9074	6722	6020	5859	5427
Serum creatinine (mg/dl)	1.62	0.57	0.61	1.1	0.58	0.53	0.48
Serum sodium (mmol/L)	135	139	136	135	137	136	137
Serum potassium (mmol/L)	4.8	4.2	4.3	4.2	4.6	4.4	4.3
Serum albumin (gm/dl)	2.8	2.56	2.51	2.41	2.6	2.8	3.2

Formatted	(
Formatted	(
Formatted	
Formatted	
Formatted	_
Formatted	
Formatted	
>	
Formatted	(
Formatted	_
Formatted	
Formatted	
Formatted	
Formatted	
Formatted	(
Formatted	
Formatted	_
Formatted	
Formatted	
Formatted	
Formatted	(
Formatted	(
Formatted	
۸	(
Formatted	<u> </u>
Formatted Formatted	(
((
Formatted	
Formatted Formatted	
Formatted Formatted Formatted Formatted	
Formatted Formatted Formatted Formatted Formatted	
Formatted Formatted Formatted Formatted Formatted Formatted	
Formatted Formatted Formatted Formatted Formatted Formatted Formatted	
Formatted Formatted Formatted Formatted Formatted Formatted Formatted Formatted	
Formatted Formatted Formatted Formatted Formatted Formatted Formatted Formatted	
Formatted Formatted Formatted Formatted Formatted Formatted Formatted Formatted Formatted Formatted	
Formatted Formatted Formatted Formatted Formatted Formatted Formatted Formatted	
Formatted Formatted Formatted Formatted Formatted Formatted Formatted Formatted Formatted Formatted	
Formatted Formatted Formatted Formatted Formatted Formatted Formatted Formatted Formatted Formatted	
Formatted	
Formatted Formatted Formatted Formatted Formatted Formatted Formatted Formatted Formatted Formatted Formatted Formatted Formatted Formatted	
Formatted	
Formatted	
Formatted	
Formatted	
Formatted	
Formatted	
Formatted	
Formatted	
Formatted	
Formatted	
Formatted Format	
Formatted Format	
Formatted Format	
Formatted Format	
Formatted Format	
Formatted	

In a hemodynamicallyhemodynamic ally unstable patient, with duodenal perforation, with COVID19 positive status; conservative management with the placement of ultrasonography guided percutaneous placement of a tube drain can be a successful treatment modality.

CONSENT

REFÉRENCES

- 1.[1] Søreide K, Thorsen K, Søreide JA. Strategies to improve the outcome of emergency surgery for perforated peptic ulcer. British Journal of Surgery. 2014 Jan;101(1):e51-64.Søreide K, Thorsen K, Søreide JA. Strategies to improve the outcome of emergency surgery for perforated peptic ulcer. Br J Surg. 2014 Jan;101(1):e51-64. doi: 10.1002/bjs.9368. Epub 2013 Nov 29. PMID: 24338777.
- 2.[2] _van Randen A, Laméris W, Luitse JS, Gorzeman M, Hesselink EJ, Dolmans DE, Peringa J, van Geloven AA, Bossuyt PM, Stoker J, Boermeester MA. The role of plain radiographs in patients with acute abdominal pain at the ED. The American journal of omergency medicine. 2011 Jul 1;29(6):582-9.van Randen A, Laméris W, Luitse JS, Gorzeman M, Hesselink EJ, Dolmans DE, et al. OPTIMA study group. The role of plain radiographs in patients with acute abdominal pain at the ED. Am J Emerg Med. 2011 Jul;29(6):582-589.e2. doi: 10.1016/j.ajem.2009.12.020. Epub 2010 Apr 24. PMID: 20825832.
- 3.[3] Lee CW, Sarosi GA. Emergency ulcer surgery. Surgical Clinics. 2011-Oct 1;91(5):1001-13.Lee CW, Sarosi GA Jr. Emergency ulcer surgery. Surg Clin North Am. 2011 Oct;91(5):1001-13. doi: 10.1016/j.suc.2011.06.008. PMID: 21889026; PMCID: PMC3811928,
- 4.[4] Moriwaki Y, Sugiyama M, Toyoda H, Kosuge T, Arata S, Iwashita M, Tahara Y, Suzuki N. Ultrasonography for the diagnosis of intraperitoneal free air in chest-abdominal-polvic blunt trauma and critical acute abdominal pain. Archives of Surgery. 2009 Feb 16;144(2):137 -41.<u>Moriwaki Y,</u> Sugiyama M, Toyoda H, Kosuge T, Arata S, Iwashita M, et al. Ultrasonography for

As per international standard or university standard, patient's consent has been collected and preserved by the authors.

COMPETING INTERESTS

Authors have declared that no competing interests exist.

- the diagnosis of intraperitoneal free air inchest-abdominal-pelvic blunt trauma and critical acute abdominal pain. <u>Arch Surg.</u> 2009 Feb;144(2):137-41; discussion 142. doi: 10.1001/archsurg.2008.553. PMID: 19221324.
- 5.[5] Berne TV, Donovan AJ. Nonoperative treatment of perforated duodenal ulcer. Archives of Surgery. 1989 Jul 1;124(7):830-2.Berne TV, Donovan AJ. Nonoperative treatment of perforated duodenal ulcer. <u>Arch Surg.</u> 1989 Jul;124(7):830-2. doi: 10.1001/archsurg.1989.0141007008401 7. PMID: 2742484.
- ŦĿ, 6.[6] Donovan AJ, Vinson Maulsby GO, Gewin JR. Selective treatment of duodenal ulcer with perforation. Annals of Surgery. 1070 May;189(5):627.Donovan AJ, Vinson TL, Maulsby GO, Gewin JR. Selective treatment of duodenal ulcer with pertoration. <u>Ann</u> May;189(5):627-36. Surg. 1979 doi: 10.1097/00000658-197905000-00013. PMID: 443915; PMCID: PMC1397180.,
- 7.[7] Bener A, Derbala MF, Al-Kaabi S, Taryam LO, Al-Ameri MM, Al-Muraikhi NM, Al-Mansoor TM. Frequency of peptic ulcer disease during and after Ramadan in a United Arab Emirates hospital. EMHJ-Eastern Mediterranean Health Journal, 12 (1-2), 105-111, 2006. 2006.Bener A, Derbala MF, Al-Kaabi S, Taryam LO, Al-Ameri MM, Al-Muraikhi NM, et al. Frequency of peptic ulcer disease during and after Ramadan in a United Arab Emirates hospital. <u>East</u> <u>Mediterr Health J.</u> 2006 Jan-Mar;12(1-2):105-11. PMID: 17037227.
- 8.[8] _____Dönderici O, Temizhan A, Küçükbaş T, Eskioglu E. Effect of Ramadan on peptic ulcer complications. Scandinavian journal of

Formatted: English (United Kingdom)	
Formatted: Font: 11 pt, English (United Kingdom)	d
Formatted: English (United Kingdom)	
Comment [D4]: •Institutional ethical clearance, and acknowledgements are missing. Please for	urnish.
Formatted: English (United Kingdom)	
Formatted: English (United Kingdom)	
Formatted: Font: 11 pt, English (United Kingdom)	d
Formatted: English (United Kingdom)	
Formatted: English (United Kingdom)	
The references should be in Vancouver : For full details on this refer to the following to university of Queensland (http://www.library.ug.edu.au/training/ /vancouv.pdf) In text citations of references must be we square brackets before punctuation in the of their first appearance in the main text Lot of errors in reference citations. Author confirm the changes done now. References list also must be numbered if same order within square brackets.	vithin e order hors to
same order within square brackets.	C
Formatted	
Formatted	((
Formatted Formatted: English (United Kingdom)	((
Formatted	<u> </u>
Formatted Formatted: English (United Kingdom) Formatted: English (United Kingdom) Formatted	(
Formatted Formatted: English (United Kingdom) Formatted: English (United Kingdom) Formatted Formatted: English (United Kingdom)	(
Formatted Formatted: English (United Kingdom) Formatted: English (United Kingdom) Formatted	((
Formatted Formatted: English (United Kingdom) Formatted: English (United Kingdom) Formatted Formatted: English (United Kingdom) Formatted: English (United Kingdom)	((
Formatted Formatted: English (United Kingdom) Formatted: English (United Kingdom) Formatted Formatted: English (United Kingdom) Formatted: English (United Kingdom) Formatted	(
Formatted Formatted: English (United Kingdom) Formatted: English (United Kingdom) Formatted Formatted: English (United Kingdom) Formatted Formatted Formatted	((
Formatted Formatted: English (United Kingdom) Formatted: English (United Kingdom) Formatted Formatted: English (United Kingdom) Formatted Formatted: Font: Italic Formatted: English (United Kingdom)	((
Formatted Formatted: English (United Kingdom) Formatted: English (United Kingdom) Formatted Formatted: English (United Kingdom) Formatted: English (United Kingdom) Formatted: Font: Italic Formatted: English (United Kingdom) Formatted: Font: Italic	((
Formatted Formatted: English (United Kingdom) Formatted: English (United Kingdom) Formatted Formatted: English (United Kingdom) Formatted: English (United Kingdom) Formatted: Font: Italic Formatted: Font: Italic Formatted: Font: Italic Formatted: English (United Kingdom)	((
Formatted Formatted: English (United Kingdom) Formatted: English (United Kingdom) Formatted Formatted: English (United Kingdom) Formatted: English (United Kingdom) Formatted: Font: Italic Formatted: English (United Kingdom) Formatted: English (United Kingdom) Formatted: English (United Kingdom) Formatted: Font: Italic	((
Formatted Formatted: English (United Kingdom) Formatted: English (United Kingdom) Formatted Formatted: English (United Kingdom) Formatted: English (United Kingdom) Formatted: Font: Italic Formatted: English (United Kingdom) Formatted: English (United Kingdom) Formatted: Font: Italic Formatted: English (United Kingdom)	((
Formatted Formatted: English (United Kingdom) Formatted: English (United Kingdom) Formatted Formatted: English (United Kingdom) Formatted: English (United Kingdom) Formatted: Font: Italic Formatted: English (United Kingdom) Formatted: English (United Kingdom) Formatted: Font: Italic Formatted: English (United Kingdom) Formatted: Font: Italic	((
Formatted Formatted: English (United Kingdom) Formatted: English (United Kingdom) Formatted Formatted: English (United Kingdom) Formatted: Font: Italic Formatted: Font: Italic Formatted: Font: Italic	((
Formatted Formatted: English (United Kingdom) Formatted: English (United Kingdom) Formatted Formatted: English (United Kingdom) Formatted: English (United Kingdom) Formatted: Font: Italic Formatted: Font: Italic	((
Formatted Formatted: English (United Kingdom) Formatted: English (United Kingdom) Formatted Formatted: English (United Kingdom) Formatted: English (United Kingdom) Formatted: Font: Italic Formatted: Font: Italic Formatted: English (United Kingdom) Formatted: English (United Kingdom) Formatted: English (United Kingdom)	((

Formatted: English (United Kingdom)

gastroenterology. 1994 Jan 1;29(7):603-6-Dönderici O, Temizhan A, Küçükbaş T, Eskioğlu E. Effect of Ramadan on peptic ulcer complications. <u>Scand J</u> Gastroenterol. 1994 Jul;29(7):603-6. doi: 10.3109/00365529409092479. PMID: 7939395.

- Ansari D, Torén W, Lindberg S, 9.[9] Pyrhönen HS, Andersson R. Diagnosis and management of duodenal perforations: a narrative review. . Scandinavian -----journal of gastroenterology. 2019 Aug 3;54(8):939-44. Ansari D, Torén W, Lindberg S, Pyrhönen HS, Andersson R. Diagnosis management of duodenal and perforations: a narrative review. Scand J Gastroenterol. 2019 Aug;54(8):939-944. doi: 10.1080/00365521.2019.1647456. Epub 2019 Jul 27. PMID: 31353983.
- Ho.[10] Amini A, Lopez RA. Duodenal Perforation. InStatPearls [Internet] 2020 Jan 14. StatPearls Publishing. Amini A, Lopez RA. Duodenal Perforation. 2020 Jan 14. In: StatPearls [Internet]. Treasure Island (FL): StatPearls Publishing; 2020 Jan–. PMID: 31971724.
- Kangas Dick A, Pricn C, Rejas

 K, Pu Q, Hamshow M, Wan E, Chawla

 K, Wiesel O. Gastrointestinal perforation

 in a critically ill patient with COVID-19

 pneumonia. SAGE Open Medical Case

 Reports.

Jul;8:2050313X20940570Kangas-Dick A,Prien C, Rojas K, Pu Q, Hamshow M,Wan E, et al. Gastrointestinalperforation in a critically ill patient withCOVID-19 pneumonia.SAGE Open MedCase Rep.2020Jul16;8:2050313X20940570.doi:10.1177/2050313X20940570.PMID:32728444; PMCID: PMC7366399.

- [12] Lenepneau I. Cas de perforation der duodenum de lien d'une ancienne cicatrice de cet intestina. *Gaz Hop.* 1839;35:137.
- 13
 Taylor H. Perforated peptic ulcer

 treated
 without
 operation.
 Lancet.

 1946;2:441–44.
 1946;2:441–44.
 1946;2:441–44.
 1946;2:441–44.
- 45.[19] <u>Songne B, Jean F, Foulatier</u> <u>O, Khalil H, Scotté M. Non operative</u> <u>treatment for perforated peptic ulcer:</u> <u>results of a prospective study.</u> <u>InAnnales de chirurgie 2004 Dec 1</u>

- [14] Dascalescu C. Andringen Bulat C, Danila R, Dodu L, Acornicesei M, Radulescu C. Taylor's method: therapeutic alternative for perforated gastroduodenal ulcer. Hepate gastroenterology. 2006;53(70):543 6-Dascalescu C, Andriescu L, Bulat C, Danila R, Dodu L, Acornicesei M, Radulescu C. Taylor's method: a therapeutic alternative for perforated ulcer. gastroduodenal Hepatogastroenterology. 2006 Jul-Aug;53(70):543-6. PMID: 16995458.
- [15] Dean HP. A Case of Perforation of a Chronic Ulcer of the Duodenum Successfully Treated by Excision: Death Two Months later from Acute Intestinal Obstruction by a Band. Br Med J. 1894 May 12;1(1741):1014-5. doi: 10.1136/bmj.1.1741.1014. PMID: 20754798; PMCID: PMC2404913.
- [16] Graham RR. The treatment of perforated duodenal ulcers. Surg Gynecol Obstet. 1937;64:235–8.
- H2-[17]
 Cellan-Jones
 CJ.
 A
 RAPID

 METHOD
 OF
 TREATMENT
 IN

 PERFORATED
 DUODENAL
 ULCER.
 Br

 Med J.
 1929
 Jun
 15;1(3571):1076-7.
 doi:

 10.1136/bmj.1.3571.1076.
 PMID:
 20774747; PMCID:
 PMC2450792.
- 43.1. Songno B, Jean F, Foulatior O, Khalil H, Sootté M. Non operative treatment for perforated poptie ulcer: resulte of a prospective study. InAnnales de chirurgie 2004 Dec 1 (Vol. 129, No. 10, pp. 578-582).
 - 144.[18] Mouly C, Chati R, Scotté M, Regimbeau JM. Therapeutie management of perforated gastroduodenal ulcer: literature review. Journal of visceral surgery. 2013 Nov 1;150(5):333 40.Mouly C, Chati R, Scotté M, Regimbeau JM. Therapeutic management of perforated gastroduodenal ulcer: literature review. J Visc J Surg. 2013 Nov;150(5):333-40. doi: 10.1016/j.jviscsurg.2013.07.001. Epub 2013 Sep 4. PMID: 24011662.

<u>(Vol. 129, No. 10, pp. 578-</u> <u>582)</u>Songne B, Jean F, Foulatier O, Khalil H, Scotté M. Traitement non opératoire des perforations d'ulcère gastroduodénal. Résultats d'une étude

Formatted: Font: Italic

Formatted: Font: Italic
Formatted: English (United Kingdom)
Formatted: Font: (Default) Arial, 10 pt, English (United Kingdom), Pattern: Clear (White)
Formatted: English (United Kingdom)
Formatted: Font: Italic
Formatted: English (United Kingdom)
Formatted: Font: (Default) Arial, 10 pt, Font color: Auto, English (United Kingdom)
Formatted: English (United Kingdom)
Formatted: Font: Italic
Formatted: Font: (Default) Arial, 10 pt, Font color: Auto, English (United Kingdom)
Formatted: English (United Kingdom)
Formatted: Font: Italic
Formatted: English (United Kingdom), Pattern: Clear (White)
Formatted: English (United Kingdom)
Formatted: Numbered + Level: 1 + Numbering Style: 1, 2, 3, + Start at: 1 + Alignment: Left + Aligned at: 0.25" + Indent at: 0.5"
Formatted: Font: 11 pt, Italic
Formatted: Font: (Default) Arial, 10 pt, English (United Kingdom), Pattern: Clear (White)
Formatted: English (United Kingdom)
Formatted: Font: Italic
Formatted: Font: Italic, English (United Kingdom)
Formatted: English (United Kingdom)
Formatted: Font: 11 pt, English (United Kingdom)
Formatted: Font: (Default) Arial, 10 pt, English (United Kingdom), Pattern: Clear (White)
Formatted: Font: 11 pt, English (United Kingdom)
Formatted: English (United Kingdom)
Formatted: English (United Kingdom)
Formatted: English (United Kingdom)
Formatted: Numbered + Level: 1 + Numbering Style: 1, 2, 3, + Start at: 1 + Alignment: Left + Aligned at: 0.25" + Indent at: 0.5"
Formatted: Number of columns: 2

prospective [Non operative treatment for perforated peptic ulcer: results of a prospective study]. <u>Ann Chir.</u> 2004 Dec;129(10):578-82. French. doi: 10.1016/j.anchir.2004.06.012. PMID: 15581818.

Formatted: Font: Italic

Formatted: English (United Kingdom)